# Third-Generation Minimally Invasive Chevron and Akin Osteotomies (MICA) in Hallux Valgus Surgery

Two-Year Follow-up of 292 Cases

Thomas L. Lewis, MBChB(Hons), BSc(Hons), MRCS, Robbie Ray, MBChB, ChM(T&O), FRCSEd(T&O), FEBOT, George Miller, BSc, MBBS, and David J. Gordon, MBChB, MRCS, MD, FRCS(T&O)

Investigation performed at The London Clinic, London, United Kingdom

**Background:** There is interest in hallux valgus deformity correction using internal fixation with the minimally invasive chevron and Akin osteotomies (MICA) technique. The objective of this study was to assess the correction measured on postoperative radiographs and clinical outcomes, using validated outcome measures, at 2 years following third-generation MICA.

**Methods:** This is a prospective single-surgeon case series of 333 consecutive feet that underwent MICA surgery between July 2014 and April 2018. The primary clinical outcome measures included the Manchester-Oxford Foot Questionnaire (MOXFQ), EuroQol-5 Dimensions-5 Level (EQ-5D-5L) Index, EuroQol-visual analogue scale (EQ-VAS), and a VAS for pain (VAS-pain). Secondary outcome measures included radiographic parameters and complication rates.

**Results:** Preoperative and 2-year postoperative patient-reported outcome measures (PROMs) were collected for 292 feet (87.7%). At a minimum 2-year follow-up, the MOXFQ scores (mean  $\pm$  standard deviation [SD]) had improved in each domain—i.e., reduced from 44.5  $\pm$  21.0 preoperatively to 9.4  $\pm$  15.8 postoperatively for pain (p < 0.001), from 38.7  $\pm$  23.4 to 6.5  $\pm$  14.6 for walking and standing (p < 0.001), and from 48.0  $\pm$  22.3 to 6.6  $\pm$  13.5 for social interaction (p < 0.001). The VAS-pain score improved from 31.4  $\pm$  22.7 preoperatively to 8.4  $\pm$  16.4 at the 2-year follow-up (p < 0.001), the 1-2 intermetatarsal angle was reduced from 15.3°  $\pm$  3.6° preoperatively to 5.7°  $\pm$  3.2° at the 2-year follow-up (p < 0.001), and the hallux valgus angle was reduced from 32.9°  $\pm$  10.2° to 8.7°  $\pm$  5.2° (p < 0.001).

**Conclusions:** The third-generation MICA provided significant improvement in clinical outcome measures at the 2-year follow-up and can be successfully used for correction of a range of hallux valgus deformities with a low rate of symptomatic recurrence.

Level of Evidence: Therapeutic Level IV. See Instructions for Authors for a complete description of levels of evidence.

inimally invasive surgery (MIS) for hallux valgus has clinical and radiographic outcomes comparable with those of traditional open osteotomy approaches<sup>1-3</sup>. Third-generation MIS for hallux valgus involves screw fixation of a distal metatarsal osteotomy site, resulting in greater stability than is provided by previous generations of the technique<sup>4.5</sup>. The MIS procedure has a learning curve of approxi-

mately 20 to 50 cases<sup>6,7</sup>. Advocates suggest that once technical

proficiency has been achieved, potential benefits include reduced

operative time, reduced morbidity, smaller scars, and quicker recovery compared with traditional open procedures<sup>1-3,8,9</sup>.

Previous studies of third-generation MIS have demonstrated improved clinical and radiographic outcomes for a wide range of hallux valgus deformities<sup>8-16</sup>. These studies are limited in number and consist of case series with small sample sizes, short follow-up, unvalidated outcomes, inconsistent techniques, and a high risk of bias. There is also substantial variability in the reporting of complications, with rates ranging from

**Disclosure:** The authors indicated that no external funding was received for any aspect of this work. The **Disclosure of Potential Conflicts of Interest** forms are provided with the online version of the article (<u>http://links.lww.com/JBJS/G425</u>).

Copyright © 2021 The Authors. Published by The Journal of Bone and Joint Surgery, Incorporated. All rights reserved. This is an open-access article distributed under the terms of the <u>Creative Commons Attribution-Non Commercial-No Derivatives License 4.0</u> (CCBY-NC-ND), where it is permissible to download and share the work provided it is properly cited. The work cannot be changed in any way or used commercially without permission from the journal.

The Journal of Bone & Joint Surgery - JBJS.org Volume 103-A • Number 13 • July 7, 2021 THIRD-GENERATION MINIMALLY INVASIVE CHEVRON AND AKIN OSTEOTOMIES (MICA) IN HALLUX VALGUS SURGERY

0% to 42%<sup>1,2</sup>. There is a need for evidence based on validated patient-reported outcome measures (PROMs) to assess third-generation MIS for hallux valgus. Thus, the aim of the present study was to measure the change in PROMs at 2 years, assess deformity correction on radiographs made in the immediate postoperative period, and report the prevalence of complications following third-generation minimally invasive chevron and Akin osteotomies (MICA) for hallux valgus.

# **Materials and Methods**

# Third-Generation MICA Technique

The surgical technique was adapted as described by Redfern and Vernois<sup>8</sup> and was similar for all cases. An extraarticular chevron osteotomy was made through a percutaneous incision at the metatarsal neck. Following displacement of the metatarsal head, the osteotomy site was fixed with 2 parallel screws. Medial ledge excision was performed, and any prominent medial exostosis were excised. A percutaneous Akin osteotomy and a lateral release of the first metatarsophalangeal joint (involving division of the lateral sesamoidphalangeal ligament) were only performed if required to fully correct the hallux valgus deformity and restore first metatarsophalangeal joint congruity. Patients were allowed full weight-bearing in a flat rigid sandal immediately and were discharged the same day.

## Study Design

This study was a prospective observational single-surgeon case series of consecutive patients.

## **Participants**

Consecutive patients ≥16 years of age who underwent primary correction of hallux valgus (of any deformity severity) were included. Patients who underwent additional forefoot procedures—e.g., hammer-toe correction or distal metaphyseal metatarsal osteotomy—were included, but those who previously had hallux valgus surgery or had degenerative joint disease of the first ray were excluded.

# Indications for MICA

Clinical judgment was used to decide on the indication for surgery. Symptoms included discomfort/pain in the medial eminence in footwear, transfer metatarsalgia, and/or symptomatic lesser-toe deformities associated with hallux valgus.

## Data Collection

Each patient completed preoperative PROMs using a tablet device, remotely connected to PROM software (Amplitude Clinical Outcomes), during their first consultation. The PROMs were specifically designed for electronic completion by patients. Procedure data and intraoperative and/or postoperative complication data were inputted prospectively by the senior author (D.J.G.). The software automatically sent patients PROM questionnaires via email 2 years following the surgery. Those who did not complete these 2-year postoperative PROMs were contacted again via email and/or by telephone to prompt them to do so.

## Outcome Measures and Study End Point

The clinical PROMs assessed were the EuroQol-5 Dimensions-5 Level (EQ-5D-5L) Index, EuroQol visual analogue scale (EQ-VAS), a VAS for pain (VAS-pain), and the Manchester-Oxford Foot Questionnaire (MOXFQ).

The EQ-5D-5L and EQ-VAS are validated quality-of-life assessment measures. The VAS-pain is a validated measure of acute and chronic pain<sup>17</sup>. The MOXFQ is a PROM used specifically for patients undergoing foot surgery and has been validated for assessment of those undergoing hallux valgus surgery<sup>18-20</sup>. The MOXFQ consists of 3 domains (walking and standing, social interaction [based on the patient's self-consciousness regarding their feet/shoes as well as the overall impact on social, recreational, work, and other everyday activities], and pain), with the score in each domain ranging from 0 (best possible score) to 100 (worst possible score). An overall summary "index" score was also calculated<sup>21</sup>. A detailed explanation of the MOXFO can be found in the Appendix. The minimal clinically important difference (MCID) has been shown to be 16, 12, and 24 for the walking and standing, pain, and social interaction domains, respectively<sup>19</sup>.

Preoperative and 6-week postoperative weight-bearing radiographs were obtained to quantify preoperative and postoperative deformity correction (not recurrence). Radiographic parameters were measured retrospectively for all patients, in February 2020, by 1 of 2 fellowship-trained consultant surgeons (1 of whom [D.J.G.] performed all of the procedures). The 1-2 intermetatarsal angle (IMA) and hallux valgus angle (HVA) were measured according to the American Orthopaedic Foot & Ankle Society technique and categorized with regard to deformity severity<sup>22,23</sup>.

Operations performed on both feet of the same patient were usually carried out consecutively; however, there were a number of simultaneous cases. Patients who underwent consecutive procedures completed a set of PROMs before each operation in order to accurately reflect their health status at that point in time. Simultaneous bilateral cases were included as independent observations, as the MOXFQ is foot-specific<sup>18</sup>.

We selected the minimum 2-year follow-up because the existing literature on the results of third-generation MICA at this time point is extremely limited and of variable quality.

Complications identified by either the patient or the surgeon in outpatient clinics were registered on electronic PROM software at the point of diagnosis. We modified the Adapted Clavien-Dindo-Sink complication classification<sup>24,25</sup> for hallux valgus surgery (Table I) and categorized all complications following a retrospective case review. Complication data were routinely collected for all patients until discharge from follow up (usually 6 months following surgery) and, beyond this, complication data were identified only if the patient reported it.

# Bias

The use of consecutive prospectively collected data reduced selection bias. The operating surgeon (D.J.G.) had performed approximately 100 MICA procedures before the start of this study, potentially reducing "learning curve errors."<sup>7</sup> These cases are not

# 1205

The Journal of Bone & Joint Surgery · JBJS.org Volume 103-A · Number 13 · July 7, 2021 THIRD-GENERATION MINIMALLY INVASIVE CHEVRON AND AKIN OSTEOTOMIES (MICA) IN HALLUX VALGUS SURGERY

Grade/Description of Complication	No. of Cases	% of Cases (95% Cl)
Grade I: adverse event with minimal clinical relevance that causes no deviation from routine follow-up during the postoperative period. Therapeutic regimens include analgesia, antibiotics, and physiotherapy. Complications include:	25	7.5 (4.7, 10.3)
Delayed wound-healing	2	0.6
Superficial cellulitis (requiring oral antibiotics)	15	4.5
Transient neurapraxia*	3	0.9
FHL tendon injury*	5	1.5
Grade II: complication that is treatable but does not require additional surgical intervention or an unplanned hospital admission. Complications include:	20	6.0 (3.5, 8.6)
Additional intraoperative fixation (e.g., Kirschner wire, additional screw)	6	1.8
Symptomatic osteotomy site displacement*	1	0.3
Symptomatic delayed union*	5	1.5
Transfer metatarsalgia/sesamoid pain	3	0.9
Intraoperative conversion to open surgery	2	0.6
Symptomatic recurrence of hallux valgus deformity	3	0.9
Grade III: complication that is treatable and requires surgical intervention or an unplanned hospital admission. Complications include:	26	7.8 (4.9 10.7)
Osteotomy site displacement: bone-screw interface failure (fracture/screw cutout)	6	1.8
Osteotomy site displacement: delayed union/malunion/nonunion	4	1.2
Symptomatic prominent screw(s)	8	2.4
Prominent bone	4	1.2
Deep infection requiring surgical debridement and washout	4	1.2
All-cause screw-removal rate	21	6.3 (3.7, 8.9)

included in this report because electronic data collection methods did not commence until 2014. Due to a change in practice setting, it was not possible to follow these cases.

# Blinding

The 2 authors (D.J.G. and R.R.) who performed the radiographic assessment and complication analysis were blinded to the PROM outcomes when doing so to reduce bias.

# Statistical Analysis Including Calculation of Study Size

A post-hoc power analysis was performed, and sample size calculations were based on an independently established MOXFQ MCID following hallux valgus surgery<sup>19</sup>. A sample of 208 feet was estimated to give a power of 0.99 and an alpha risk of 1%. A paired t test for parametric data and a Wilcoxon signed rank test for non-parametric data were used. All analyses were performed with the Python SciPy package<sup>26</sup>. Significance was defined as p < 0.05.

Associations between preoperative clinical and radiographic variables and the change in the 2-year MOXFQ index score compared with preoperatively were identified with a multivariable linear regression model built using ordinary least squares regression.

# **IDEAL Stage**

This study followed Stage 2B of the IDEAL (Idea, Development, Exploration, Assessment, Long-term Follow-up) Framework<sup>27</sup>.

## **Ethical Approval**

Local institutional review board approval was obtained, and all participants provided informed consent.

# Results

# Patient Demographics

B etween July 2014 and April 2018, 230 consecutive patients (214 female and 16 male) with a mean age of 55.0 years (range, 23.5 to 84.9 years; standard deviation [SD], 12.1 years) underwent primary MICA. A total of 333 feet (166 left and 167 right) were treated. Sixty-nine patients had the operation performed on both feet (a total

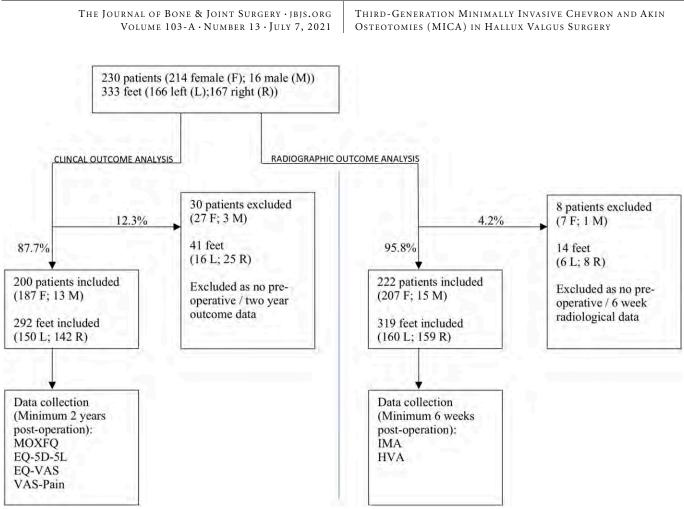

Fig. 1

A flowchart of patient participation in this study including the proportions analyzed for clinical and radiographic outcomes.

of 138 feet; 41.4%) on the same day. Figure 1 demonstrates the participant flowchart for clinical and radiographic analysis.

## **PROMs**

Preoperative and 2-year PROMs were collected from 200 patients (187 female and 13 male) with 292 involved feet (150 left and 142

right). Thus, the PROM completion rate was 87.7% (292 of 333). The mean follow-up was 2.5 years (range, 2.0 to 5.5 years). A summary of the PROM scores is provided in Table II. There was a significant improvement that was greater than the MCID in each of the MOXFQ domains<sup>19</sup>. The quality-of-life assessment PROMs all improved significantly with the exception of the EQ-VAS.

	Preope	rative Score	Postope	erative Score	Change		
Outcome Measure	$\text{Mean} \pm \text{SD}$	Median (IQR)	$\text{Mean} \pm \text{SD}$	Median (IQR)	$\text{Mean} \pm \text{SD}$	95% CI	P Value
MOXFQ							
Walking and standing	$38.7\pm23.4$	39.0 (18.0-57.0)	$6.5 \pm 14.6$	0.0 (0.0-1.0)	$-32.2\pm25.5$	-33.7, -30.7	< 0.001
Social interaction	$48.0\pm22.3$	50.0 (31.0-63.0)	$6.6 \pm 13.5$	0.0 (0.0-6.0)	$-41.3\pm24.7$	-42.8, -39.9	< 0.002
Pain	$44.5\pm21.0$	45.0 (30.0-60.0)	$9.4 \pm 15.8$	0.0 (0.0-15.0)	$-35.1\pm23.7$	-36.5, -33.7	< 0.002
Index	$42.8 \pm 19.8$	45.3 (26.8-58.4)	$7.4 \pm 13.2$	0.0 (0.0-7.8)	$-35.4\pm21.9$	-36.7, -34.1	<0.002
Q-5D-5L Index	$0.75\pm0.14$	0.77 (0.71-0.84)	$0.90\pm0.13$	1.00 (0.84-1.00)	$\textbf{0.17} \pm \textbf{0.16}$	0.15, 0.18	< 0.002
Q-VAS	$83.5\pm14.9$	88.0 (79.0-92.0)	$84.2 \pm 16.9$	89.0 (80.0-95.0)	$\textbf{0.8} \pm \textbf{18.5}$	-2.1, 0.5	0.563
/AS-pain	31.4 ± 22.7	27.0 (12.0-49.0)	8.4 ± 16.4	1.0 (0.0-8.0)	$-22.9 \pm 26.4$	-24.7, -21.2	<0.001

\*SD = standard deviation, IQR = interquartile range, CI = confidence interval, MOXFQ = Manchester-Oxford Foot Questionnaire, and VAS = visual analogue scale.

# 1206

THIRD-GENERATION MINIMALLY INVASIVE CHEVRON AND AKIN OSTEOTOMIES (MICA) IN HALLUX VALGUS SURGERY

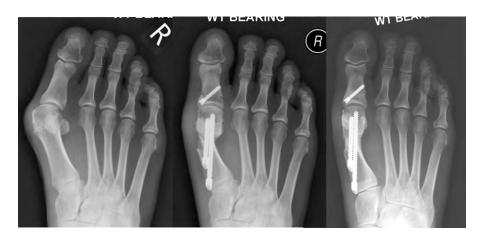

#### Fig. 2

Radiographs made before (left) and 6 weeks (middle) and 6 months (right) after a third-generation MICA with screw fixation. The patient had union of the osteotomy site and resolution of soft-tissue swelling.

#### Radiographic Outcomes

Deformity correction was measured on preoperative and 6-week postoperative radiographs for 95.8% (319) of the feet (Fig. 2). There was a significant improvement in the IMA and HVA on the 6-week postoperative radiographs (Tables III and Tables IV). The maximum IMA correction was  $21.2^{\circ}$  (from  $27.0^{\circ}$  preoperatively to  $5.8^{\circ}$  at 6 weeks) while the maximum HVA correction was  $51.3^{\circ}$  (from  $53.8^{\circ}$  to  $2.5^{\circ}$ ).

## Complications

The grades and rates of complications are shown in Table I. The rate of grade-2 and 3 complications combined was 13.8%, and the overall complication rate was 21.3% (95% confidence interval [CI] = 16.9% to 25.7%). The all-cause screw-removal rate was 6.3% (n = 21 feet). Three feet (0.9%) had clinical and radiographic evidence of recurrent hallux valgus following the MICA. One of these recurrences was due to undercorrection by the chevron osteotomy and failure of the Akin osteotomy screw due to cutout, the second was due to undercorrection by the chevron osteotomy, and the third was due to soft-tissue stretching over a prolonged

TABLE III Radiographic Hallux Valgus	Deformity Categories
Category*	No. (%) of Feet
Mild: HVA 15° to <20° and/or IMA 9° to <14°	25 (7.8%)
Moderate: HVA 20° to $<\!\!40^\circ$ and/or IMA 14° to $<\!\!20^\circ$	209 (65.5%)
Severe: HVA ≥40° and/or IMA ≥20°	85 (26.6%)
Total	319

\*HVA = hallux valgus angle, and IMA = 1-2 intermetatarsal angle. When the HVA and IMA in the same patient did not fit into the same category, the more severe of the 2 angles was used to represent the severity of the deformity<sup>20</sup>. period of time. One case of chevron screw cutout required revision MICA fixation.

Patients with postoperative displacement of the osteotomy site had ongoing clinical and radiographic follow-up until union occurred. Osteotomy site displacement occasionally resulted in metatarsal shortening (which was not measured) and/ or minor loss of correction by the time of osseous union; however, none of these cases met the criteria for recurrence.

A grade-1 complication of note was flexor hallucis longus (FHL) tendon injury (prevalence = 1.5%); this may have occurred during the lateral release as the FHL may have displaced to a lateral position, which can happen particularly in cases with severe deformities. FHL tendon injury has not been commonly reported, which we believe is most likely due to the small case numbers previously published and the subtle clinical consequences of the complication. A recent cadaveric study from the Groupe de Recherche et d'Etude en Chirurgie Mini-Invasive du Pied (GRECMIP) showed 1 case of complete FHL tendon laceration in 22 feet<sup>28</sup>, supporting our suspicion that this complication is underreported in the literature.

There were no cases of osteonecrosis of the first metatarsal head or symptomatic dorsal or plantar malunion, although the study procedures were not designed to detect them. There were no clinically apparent deep vein thromboses or pulmonary emboli at any point during follow-up.

#### Multivariable Linear Regression Analysis

The results of the multivariable linear regression model are shown in Table V. We identified a ceiling effect of the MOXFQ index score at 2 years and therefore decided to utilize the 2-year change in MOXFQ index score compared with preoperatively as the outcome measure. The  $R^2$  of the model was 0.912. The only radiographic variable significantly associated with the change in the MOXFQ index score was the change in the HVA. Neither preoperative nor postoperative deformity as measured on radiographs was associated with the change in the MOXFQ index score. We also did not find an association between the EQ-5D PROMs and the change in the MOXFQ index score. The Journal of Bone & Joint Surgery • JBJS.org Volume 103-A • Number 13 • July 7, 2021 THIRD-GENERATION MINIMALLY INVASIVE CHEVRON AND AKIN OSTEOTOMIES (MICA) IN HALLUX VALGUS SURGERY

	IMA (deg)				HVA (deg)				
	Preop.	Postop.	Mean Deformity Correction	P Value	Preop.	Postop.	Mean Deformity Correction	P Valu	
$Mean \pm SD$	$15.3 \pm 3.6$	5.7 ± 3.2	9.6 ± 3.8	<0.001	32.9 ± 10.2	8.7 ± 5.2	24.1 ± 9.7	<0.00	
Minimum	6.5	-0.7 (valgus)			8.6	-4.1 (varus)			
Maximum	27.0	18.1			63.9	32.1			

## **Discussion**

T o our knowledge, this prospective study is the largest series of third-generation MICA procedures demonstrating, with use of validated outcome measures, the effectiveness of the technique for hallux valgus deformity correction.

# **MOXFQ** Score

The MOXFQ is a PROM specifically validated for the assessment of hallux valgus<sup>19</sup>. A significant improvement between preoperatively and 2 years postoperatively was demonstrated in all domains (walking and standing, social interaction, and pain). The mean improvement in each domain was greater than the MCID, demonstrating the clinical efficacy of MICA<sup>19</sup>. Table VI shows that the mean MOXFQ scores were lower than those in other studies investigating the third-generation MICA technique<sup>12,13,16</sup>. As in those other studies, we demonstrated a significant improvement in social interaction following hallux

valgus surgery, suggesting that the patients' self-consciousness regarding their feet and shoes as well as the adverse overall impact of the deformity on social, recreational, work, and other everyday activities significantly decreased following surgery. The mean preoperative and postoperative scores were lower than those in the comparative studies, which may reflect the different practice settings, sample size, and follow-up duration. The use of validated PROMs allows comparison with other osteotomy techniques for correction of hallux valgus. For example, this study demonstrated a greater mean improvement in every MOXFQ domain compared with a large study using the scarf osteotomy technique<sup>19</sup>.

There was a significant improvement in quality of life as reflected by the EQ-5D-5L Index and VAS-pain score although no significant change in the EQ-VAS score. This is likely due to the latter scale measuring an overall quality of health and potentially not being sensitive enough to pick up changes

Preop. Variable†	Coefficient	SE	Odds Ratio	95% CI	P Value
MOXFQ					
Pain	0.094	0.070	1.09	0.96-1.26	0.182
Social interaction	0.383	0.062	1.47	1.30-1.66	<0.001
Walking/standing	0.454	0.071	1.57	1.37-1.81	<0.001
Radiographic deformity					
Preop. IMA	0.338	0.203	1.40	0.94-2.09	0.098
Preop. HVA	0.022	0.086	1.02	0.86-1.21	0.796
Postop. IMA	0.049	0.211	1.05	0.69-1.59	0.818
Postop. HVA	0.207	0.126	1.23	0.96-1.58	0.103
IMA deformity correction	0.289	0.182	1.34	0.93-1.91	0.114
HVA deformity correction	-0.185	0.090	0.83	0.70-0.99	0.042
EQ-5D-5L Index	-6.565	8.892	<0.01	<0.01->100	0.461
EQ-VAS	0.113	0.072	1.12	0.97-1.29	0.121
VAS-pain	-0.073	0.048	0.93	0.85-1.02	0.135
Age	-0.224	0.086	0.80	0.67-0.95	0.010

\*SE = standard error of coefficient, CI = confidence interval for odds ratio, MOXFQ = Manchester-Oxford Foot Questionnaire, IMA = 1-2 intermetatarsal angle, and HVA = hallux valgus angle. †Bolded variables indicate a significant association. THE JOURNAL OF BONE & JOINT SURGERY · JBJS.ORG VOLUME 103-A · NUMBER 13 · JULY 7, 2021

THIRD-GENERATION MINIMALLY INVASIVE CHEVRON AND AKIN OSTEOTOMIES (MICA) IN HALLUX VALGUS SURGERY

following hallux valgus correction. Lai et al. found an improvement in both physical and mental function subscale scores of the Short Form-36 (SF-36) quality-of-life assessment measure following MIS osteotomies; however, they did not report if this was statistically significant<sup>9</sup>.

# Radiographic Outcomes

This study included a wide range of hallux valgus deformities, with >25% categorized as "severe" preoperatively. The mean preoperative IMA and HVA and postoperative deformity correction in this study were greater than or comparable with those in other series<sup>8-10,12-16,29,30</sup> (Table VI). This supports the view that MICA can be used to treat a wide range of deformity severity. However, radiographic follow-up was not routinely extended beyond 6 weeks; therefore, it is unknown whether the HVA and IMA correction is maintained over time. Rates of hallux valgus recurrence after surgery have been reported to be as high as 16%<sup>31</sup>. The rate of symptomatic recurrence was only 0.9% in our study, although radiographs were not obtained after 6 weeks unless there were clinical concerns. Therefore, we are unable to be certain about the radiographic recurrence rate after MICA. The HVA and IMA can progressively deteriorate following hallux valgus correction<sup>32</sup>; however, Kaufmann et al. found only minor loss of HVA/ IMA correction between 6 weeks and 12 weeks, 9 months, and 5 years after use of a second-generation MIS technique<sup>33</sup>.

# Complications

First and second-generation percutaneous hallux valgus surgery (without internal fixation) has been shown to be followed by high rates of loss of correction or malunion<sup>34</sup> with complication rates ranging between 0% and 42%<sup>10,35</sup>. Higher complication rates have

been associated with early-learning-curve experiences as this is a technically demanding procedure that requires specific training and performing approximately 20 to 50 cases to reach technical proficiency<sup>6,7</sup>. The overall adverse-event rate in this study was 21.3% although the rate of major complications (necessitating a return to the operating theater) was 7.8%, including a deep infection rate of 1.2%. The all-cause screw-removal rate was 6.3%, which was lower than that in the majority of other thirdgeneration-MIS studies (Table VI). There were no patientreported cases of stiffness of the first metatarsophalangeal joint or metatarsal head osteonecrosis, as others have reported<sup>1,3,35,36</sup>, although we did not typically obtain radiographs beyond 6 weeks postoperatively. The complication rates that we reported are comparable with those in other series of third-generation MIS, as seen in Table VI, although there is substantial variation in the quality of complication reporting in the MIS literature.

# Multivariable Linear Regression Analysis

The model identified that the significant factors affecting the change in the MOXFQ index score following MICA are the preoperative MOXFQ scores in the social interaction and walking/standing domains, change in the HVA, and age. The effect of the other variables on the change in the MOXFQ index score varied but none were statistically significant. The multivariable linear regression results are consistent with expected findings in clinical practice-for example, patients with an improvement in the HVA may well be expected to have an improvement in their MOXFQ index score. The preoperative MOXFQ pain score was not significantly related to the change in the MOXFQ index score 2 years following surgery. We were unable to identify other studies performing regression analysis for minimally invasive hallux valgus surgery, which prevented us from making

TABLE VI MOXFQ and Radiographic Outcomes from Other Studies Investigating Third-Generation Minimally Invasive Osteotomies for Hallux Valgus Correction<sup>\*</sup>

Studies Reporting Third-Generation MIS	No. of	Mean Follow-up <i>(mo)</i>	Mean Preop./Postop. MOXFQ Score			Mean Preop./Postop. Radiographic Deformity (deg)		Adverse Event or Complication	Screw-Remova
	Feet		Pain	Walking/Standing	Social Interaction	IMA	HVA	Rate (%)	Rate (%)
Present study	292	30	44.5/9.4	38.7/6.5	48.0/6.6	15.3/5.7	32.9/8.7	21.3	6.3
Brogan et al. <sup>12</sup> (2014)	45	6	50.8/17.4	43.2/9.8	47.6/13.1	14.6/7.1	30.5/10.4	6.67	2.2
Brogan et al. <sup>16</sup> (2016)	48	24	49.2/16.5	42.6/9.2	49.2/24.3	11.7/4.4	26.6/10.4	18.8	8.3
Holme et al. <sup>13</sup> (2020)	40	12	65.6/10.9	56.3/8.7	53.4/9.7	13.2/6.7	31.7/12.1	10.0	10.0
Lee et al.15 (2017)	25	6				15.6/6.4	31.4/7.6	13.3	24.0
Jowett and Bedi <sup>10</sup> (2017)	106	25				14/7.6	29.7/10.3	42	15.1
Lucas y Hernandez et al. <sup>14</sup> (2016)	45	60				11.8/7.9	26.6/9.6	15.5	8.9
Frigg et al. <sup>29</sup> (2019)	48	24				13/6	25/7	31.3	27.1
Lam et al. <sup>30</sup> (2015)	23	18				13.8/8.0	31.7/14.4	17	26.1
Redfern and Vernois <sup>8</sup> (2016)	100	12-36				14.5/5.5	33.7/7.3	2	2.1
Lai et al. <sup>9</sup> (2018)	29	24				14.6/10.3	29.9/8.8	0	16.7

The Journal of Bone & Joint Surgery • JBJS.org Volume 103-A • Number 13 • July 7, 2021 THIRD-GENERATION MINIMALLY INVASIVE CHEVRON AND AKIN OSTEOTOMIES (MICA) IN HALLUX VALGUS SURGERY

comparisons. However, Chong et al. performed regression analysis on a population consisting predominantly of patients treated with scarf osteotomies and found no association between radiographic evidence of severity or the degree of correction and the MOXFQ score; the latter finding contradicts ours<sup>37</sup>.

## Strengths

The strengths of this study include the large number of feet (292 for the MOXFQ analysis and 319 for the radiographic analysis) and utilization of validated outcome measures. Data were collected prospectively for consecutive patients, and there was an in-depth analysis of all adverse events. There was consistency in operative technique, as it was a single-surgeon series (accounting for the learning curve). Patients with a severe HVA or IMA were not excluded from surgery, enabling a valid assessment of third-generation MICA for a large spectrum of deformities. The duration of and small loss to follow-up provide representative insight into the 2-year outcomes of this technique.

# Limitations

The main limitation of this study is the lack of long-term radiographic follow-up, which may lead to a different estimation of the recurrence rate, osteonecrosis, and degenerative changes. Radiographic assessments were based on imaging performed 6 weeks postoperatively, when incomplete weight-bearing on the medial column may have potentially altered the "true" IMA and HVA<sup>38</sup>. Also, the high female sex proportion in this cohort may reduce the applicability of this procedure in males. In addition, because there was no comparator cohort, we were unable to compare MICA with other osteotomy techniques.

## Generalizability

The results are generalizable to the wider population of patients once the practicing surgeon has achieved technical proficiency. The range of preoperative deformities and the pragmatic treatment of related lesser-toe abnormalities reflect true clinical practice. The PROMs used are validated and will allow surgeons to draw a comparison between studies of different osteotomy techniques.

# Conclusions

The third-generation MICA technique provided significant improvement in clinical measures at a 2-year followup with a low rate of symptomatic recurrence in our study of a wide range of hallux valgus deformities. Future research with radiographic and comparative studies to define the role of MICA in treatment for hallux valgus is required.

# Appendix

EA Supporting material provided by the authors is posted with the online version of this article as a data supplement at jbjs.org (http://links.lww.com/JBJS/G426).

Note: The authors thank Mollie Cresswell from Amplitude Clinical Outcomes for her help with this study.

Thomas L. Lewis, MBChB(Hons), BSc(Hons), MRCS<sup>1</sup> Robbie Ray, MBChB, ChM(T&O), FRCSEd(T&O), FEBOT<sup>1</sup> George Miller, BSc, MBBS<sup>2</sup> David J. Gordon, MBChB, MRCS, MD, FRCS(T&O)<sup>3</sup>

<sup>1</sup>King's Foot and Ankle Unit, King's College Hospital NHS Foundation Trust, London, United Kingdom

<sup>2</sup>Guy's and St Thomas' NHS Foundation Trust, London, United Kingdom

<sup>3</sup>The London Clinic, London, United Kingdom

Email address for D.J. Gordon: research@davidgordonortho.com

ORCID iD for T.L. Lewis: <u>0000-0002-4167-7427</u> ORCID iD for R. Ray: <u>0000-0002-7411-9720</u> ORCID iD for G. Miller: <u>0000-0002-3687-9876</u> ORCID iD for D.J. Gordon: <u>0000-0003-2188-7766</u>

#### References

**1.** Bia A, Guerra-Pinto F, Pereira BS, Corte-Real N, Oliva XM. Percutaneous osteotomies in hallux valgus: a systematic review. J Foot Ankle Surg. 2018 Jan-Feb;57(1): 123-30. Epub 2017 Sep 1.

2. Malagelada F, Sahirad C, Dalmau-Pastor M, Vega J, Bhumbra R, Manzanares-Céspedes MC, Laffenêtre O. Minimally invasive surgery for hallux valgus: a systematic review of current surgical techniques. Int Orthop. 2019 Mar;43(3):625-37. Epub 2018 Sep 14.

**3.** Maffulli N, Longo UG, Marinozzi A, Denaro V. Hallux valgus: effectiveness and safety of minimally invasive surgery. A systematic review. Br Med Bull. 2011;97: 149-67. Epub 2010 Aug 14.

**4.** del Vecchio JJ, Dalmau-Pastor M, Ghioldi ME. Third-generation percutaneous forefoot surgery. In: Badekas T, editor. Update in management of foot and ankle disorders. InTechOpen; 2018. p 101-114.

**5.** Del Vecchio JJ, Ghioldi ME. Evolution of minimally invasive surgery in hallux valgus. Foot Ankle Clin. 2020 Mar;25(1):79-95. Epub 2019 Nov 30.

Palmanovich E, Ohana N, Atzmon R, Slevin O, Brin Y, Feldman V, Segal D. MICA: a learning curve. J Foot Ankle Surg. 2020 Jul-Aug;59(4):781-3. Epub 2020 Apr 25.
Bedi H, Hickey B. Learning curve for minimally invasive surgery and how to minimize it. Foot Ankle Clin. 2020 Sep;25(3):361-71. Epub 2020 Jul 11.

8. Redfern D, Vernois J. Minimally Invasive chevron Akin (MICA) for correction of hallux valgus. Tech Foot Ankle Surg. 2016 Mar;15(1):3-11.

9. Lai MC, Rikhraj IS, Woo YL, Yeo W, Ng YCS, Koo K. Clinical and radiological outcomes comparing percutaneous chevron-Akin osteotomies vs open scarf-Akin

osteotomies for hallux valgus. Foot Ankle Int. 2018 Mar;39(3):311-7. Epub 2017 Dec 14.

**10.** Jowett CRJ, Bedi HS. Preliminary results and learning curve of the minimally invasive chevron Akin operation for hallux valgus. J Foot Ankle Surg. 2017 May-Jun; 56(3):445-52. Epub 2017 Feb 22.

**11.** Lam P, Lee M, Xing J, Di Nallo M. Percutaneous surgery for mild to moderate hallux valgus. Foot Ankle Clin. 2016 Sep;21(3):459-77.

**12.** Brogan K, Voller T, Gee C, Borbely T, Palmer S. Third-generation minimally invasive correction of hallux valgus: technique and early outcomes. Int Orthop. 2014 Oct;38(10):2115-21. Epub 2014 Aug 17.

**13.** Holme TJ, Sivaloganathan SS, Patel B, Kunasingam K. Third-generation minimally invasive chevron Akin osteotomy for hallux valgus. Foot Ankle Int. 2020 Jan; 41(1):50-6. Epub 2019 Sep 14.

**14.** Lucas y Hernandez J, Golanó P, Roshan-Zamir S, Darcel V, Chauveaux D, Laffenêtre O. Treatment of moderate hallux valgus by percutaneous, extra-articular reverse-L chevron (PERC) osteotomy. Bone Joint J. 2016 Mar;98-B(3):365-73.

**15.** Lee M, Walsh J, Smith MM, Ling J, Wines A, Lam P. Hallux valgus correction comparing percutaneous chevron/Akin (PECA) and open scarf/Akin osteotomies. Foot Ankle Int. 2017 Aug;38(8):838-46. Epub 2017 May 5.

**16.** Brogan K, Lindisfarne E, Akehurst H, Farook U, Shrier W, Palmer S. Minimally invasive and open distal chevron osteotomy for mild to moderate hallux valgus. Foot Ankle Int. 2016 Nov;37(11):1197-204. Epub 2016 Jul 4.

THE JOURNAL OF BONE & JOINT SURGERY JBJS.ORG VOLUME 103-A • NUMBER 13 • JULY 7, 2021

Price DD, McGrath PA, Rafii A, Buckingham B. The validation of visual analogue scales as ratio scale measures for chronic and experimental pain. Pain. 1983 Sep;17(1):45-56.
Dawson J, Coffey J, Doll H, Lavis G, Cooke P, Herron M, Jenkinson C. A patient based questionnaire to assess outcomes of foot surgery: validation in the context of surgery for hallux valgus. Qual Life Res. 2006 Sep;15(7):1211-22. Epub 2006 Sep 25.
Dawson J, Doll H, Coffey J, Jenkinson C; Oxford and Birmingham Foot and Ankle Clinical Research Group. Responsiveness and minimally important change for the Manchester-Oxford Foot Questionnaire (MOXFQ) compared with AOFAS and SF-36 assessments following surgery for hallux valgus. Osteoarthritis Cartilage. 2007 Aug; 15(8):918-31. Epub 2007 Mar 26.

**20.** Dawson J, Boller I, Doll H, Lavis G, Sharp R, Cooke P, Jenkinson C. Responsiveness of the Manchester-Oxford Foot Questionnaire (MOXFQ) compared with AOFAS, SF-36 and EQ-5D assessments following foot or ankle surgery. J Bone Joint Surg Br. 2012 Feb;94(2):215-21.

**21.** Morley D, Jenkinson C, Doll H, Lavis G, Sharp R, Cooke P, Dawson J. The Manchester-Oxford Foot Questionnaire (MOXFQ): development and validation of a summary index score. Bone Joint Res. 2013 Apr 3;2(4):66-9.

**22.** Coughlin MJ, Saltzman CL, Nunley JA 2nd. Angular measurements in the evaluation of hallux valgus deformities: a report of the ad hoc committee of the American Orthopaedic Foot & Ankle Society on angular measurements. Foot Ankle Int. 2002 Jan;23(1):68-74.

**23.** Robinson AHN, Limbers JP. Modern concepts in the treatment of hallux valgus. J Bone Joint Surg Br. 2005 Aug;87(8):1038-45.

**24.** Sink EL, Leunig M, Zaltz I, Gilbert JC, Clohisy J; Academic Network for Conservational Hip Outcomes Research Group. Reliability of a complication classification system for orthopaedic surgery. Clin Orthop Relat Res. 2012 Aug;470(8):2220-6. Epub 2012 Apr 19.

**25.** Dodwell ER, Pathy R, Widmann RF, Green DW, Scher DM, Blanco JS, Doyle SM, Daluiski A, Sink EL. Reliability of the modified Clavien-Dindo-Sink complication classification system in pediatric orthopaedic surgery. JB JS Open Access. 2018 Oct 23;3(4):e0020.

**26.** Virtanen P, Gommers R, Oliphant TE, Haberland M, Reddy T, Cournapeau D, Burovski E, Peterson P, Weckesser W, Bright J, van der Walt SJ, Brett M, Wilson J, Millman KJ, Mayorov N, Nelson ARJ, Jones E, Kern R, Larson E, Carey CJ, Polat İ, Feng Y, Moore EW, VanderPlas J, Laxalde D, Perktold J, Cimrman R, Henriksen I, Quintero EA, Harris CR, Archibald AM, Ribeiro AH, Pedregosa F, van Mulbregt P; SciPy 1.0: fundamental algorithms for scientific computing in Python. Nat Methods. 2020 Mar;17(3):261-72. Epub 2020 Feb 3.

27. McCulloch P, Altman DG, Campbell WB, Flum DR, Glasziou P, Marshall JC, Nicholl J, Aronson JK, Barkun JS, Blazeby JM, Boutron IC, Campbell WB, Clavien PA, Cook JA, Ergina PL, Feldman LS, Flum DR, Maddern GJ, Nicholl J, Reeves BC, Seiler CM,

THIRD-GENERATION MINIMALLY INVASIVE CHEVRON AND AKIN OSTEOTOMIES (MICA) IN HALLUX VALGUS SURGERY

Strasberg SM, Meakins JL, Ashby D, Black N, Bunker J, Burton M, Campbell M, Chalkidou K, Chalmers I, de Leval M, Deeks J, Ergina PL, Grant A, Gray M, Greenhalgh R, Jenicek M, Kehoe S, Lilford R, Littlejohns P, Loke Y, Madhock R, McPherson K, Meakins J, Rothwell P, Summerskill B, Taggart D, Tekkis P, Thompson M, Treasure T, Trohler U, Vandenbroucke J; Balliol Collaboration. No surgical innovation without evaluation: the IDEAL recommendations. Lancet. 2009 Sep 26;374(9695):1105-12.

**28.** Dalmau-Pastor M, Malagelada F, Cordier G, Del Vecchio JJ, Ghioldi ME, Vega J. Anatomical study of minimally invasive lateral release techniques for hallux valgus treatment. Foot Ankle Int. 2020 Aug;41(8):984-92. Epub 2020 May 26.

**29.** Frigg A, Zaugg S, Maquieira G, Pellegrino A. Stiffness and range of motion after minimally invasive chevron-Akin and open scarf-Akin procedures. Foot Ankle Int. 2019 May;40(5):515-25. Epub 2019 Jan 28.

**30.** Lam KLK, Kong SW, Chow YH. Percutaneous chevron osteotomy in treating hallux valgus: Hong Kong experience and mid-term results. J Orthop Trauma Rehab. 2015;19(1):25-30.

**31.** Lee KT, Park YU, Jegal H, Lee TH. Deceptions in hallux valgus: what to look for to limit failures. Foot Ankle Clin. 2014 Sep;19(3):361-70. Epub 2014 Jul 2.

**32.** Park CH, Lee WC. Recurrence of hallux valgus can be predicted from immediate postoperative non-weight-bearing radiographs. J Bone Joint Surg Am. 2017 Jul 19; 99(14):1190-7.

**33.** Kaufmann G, Mörtlbauer L, Hofer-Picout P, Dammerer D, Ban M, Liebensteiner M. Five-year follow-up of minimally invasive distal metatarsal chevron osteotomy in comparison with the open technique: a randomized controlled trial. J Bone Joint Surg Am. 2020 May 20;102(10):873-9. Epub 2020 Mar 5.

**34.** Kadakia AR, Smerek JP, Myerson MS. Radiographic results after percutaneous distal metatarsal osteotomy for correction of hallux valgus deformity. Foot Ankle Int. 2007 Mar;28(3):355-60.

**35.** Filippi J, Briceno J. Complications after metatarsal osteotomies for hallux valgus: malunion, nonunion, avascular necrosis, and metatarsophalangeal osteoarthritis. Foot Ankle Clin. 2020 Mar;25(1):169-82. Epub 2019 Nov 26.

**36.** de Lavigne C, Guillo S, Laffenêtre O, De Prado M, 2nd GRECMIP. The treatment of hallux valgus with the mini-invasive technique. Interactive Surgery. 2007; 2:31-7.

**37.** Chong A, Nazarian N, Chandrananth J, Tacey M, Shepherd D, Tran P. Surgery for the correction of hallux valgus: minimum five-year results with a validated patient-reported outcome tool and regression analysis. Bone Joint J. 2015 Feb;97-B(2): 208-14.

**38.** Kuyucu E, Ceylan HH, Surucu S, Erdil I, Kara A, Gulenc BG, Bulbul M, Erdil M. The effect of incorrect foot placement on the accuracy of radiographic measurements of the hallux valgus and inter-metatarsal angles for treating hallux valgus. Acta Chir Orthop Traumatol Cech. 2017;84(3):196-201.